

**Universitatea de Stat de Medicină și Farmacie
"Nicolae Testemițanu"**

Catedra de Anatomie a omului

ANATOMIE SECȚIONALĂ

Sectional Anatomy

Lecturer Lilian Globa





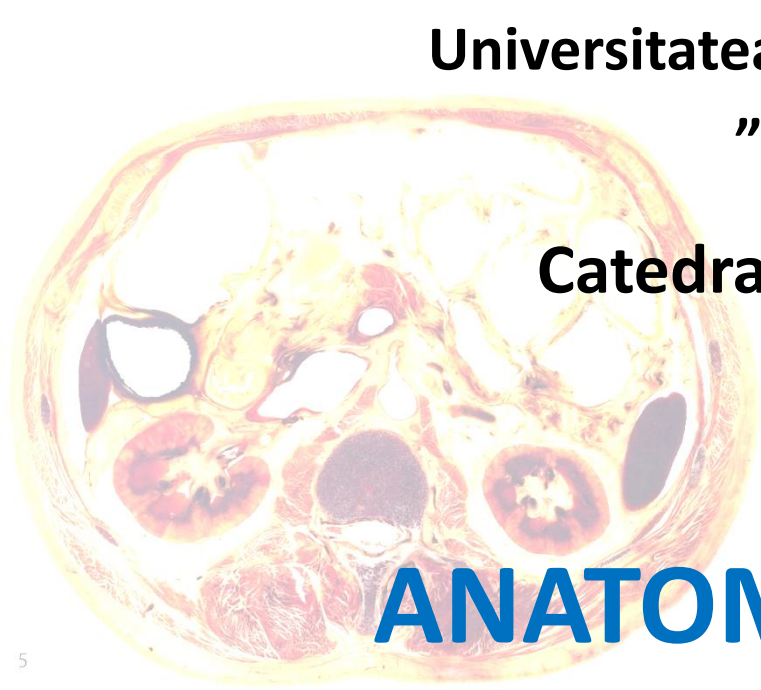

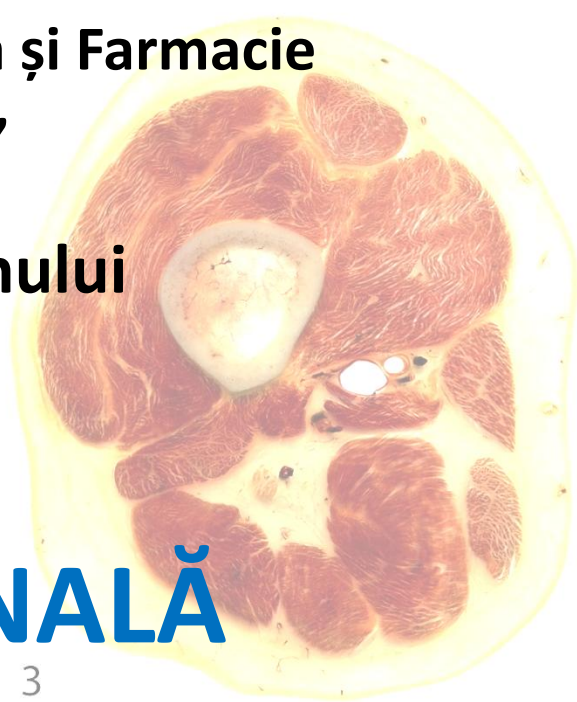

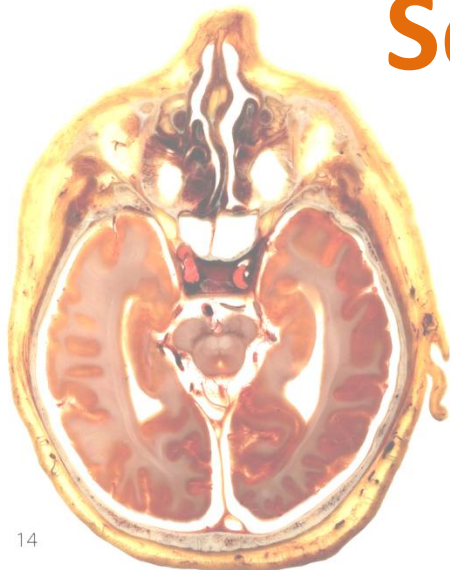

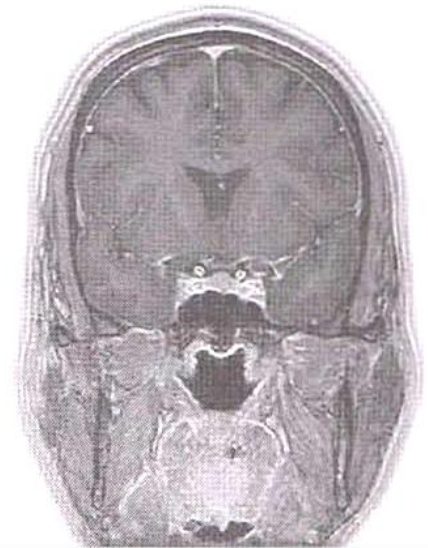

**CD 8.5.1 CURRICULUM DISCIPLINĂ
PENTRU STUDII UNIVERSITARE**

Redacția:	07
Data:	15.04.2019
Pag.	1/10

**FACULTATEA DE MEDICINĂ
PROGRAMĂ DE STUDII 0912.1 MEDICINĂ
CATEDRA DE ANATOMIE A OMULUI**

APROBATĂ

la ședința Comisiei de asigurare a calității și
evaluării curriculare facultatea Medicină
Proces verbal Nr. 2 din 5-11. 2019

Președinte
conf.univ., dr. hab. șt. med.

Suman Serghei

APROBATĂ

la ședința Consiliului Facultății de Medicină nr. 1
Proces verbal Nr. 2 din 19 11 2019

Decanul Facultății,
conf.univ., dr. hab. șt. med.

Plăcintă Gheorghe

APROBATĂ

la ședința Catedrei de anatomie a omului
Proces verbal nr. 15 din 11.06.2019
Șef catedră, dr. hab. șt. med. prof. univ.

Catereniuc Ilia

CURRICULUM

DISCIPLINA ANATOMIA OMULUI
Anatomia sectională

Studii integrate

Tipul cursului: **Disciplină opțională**







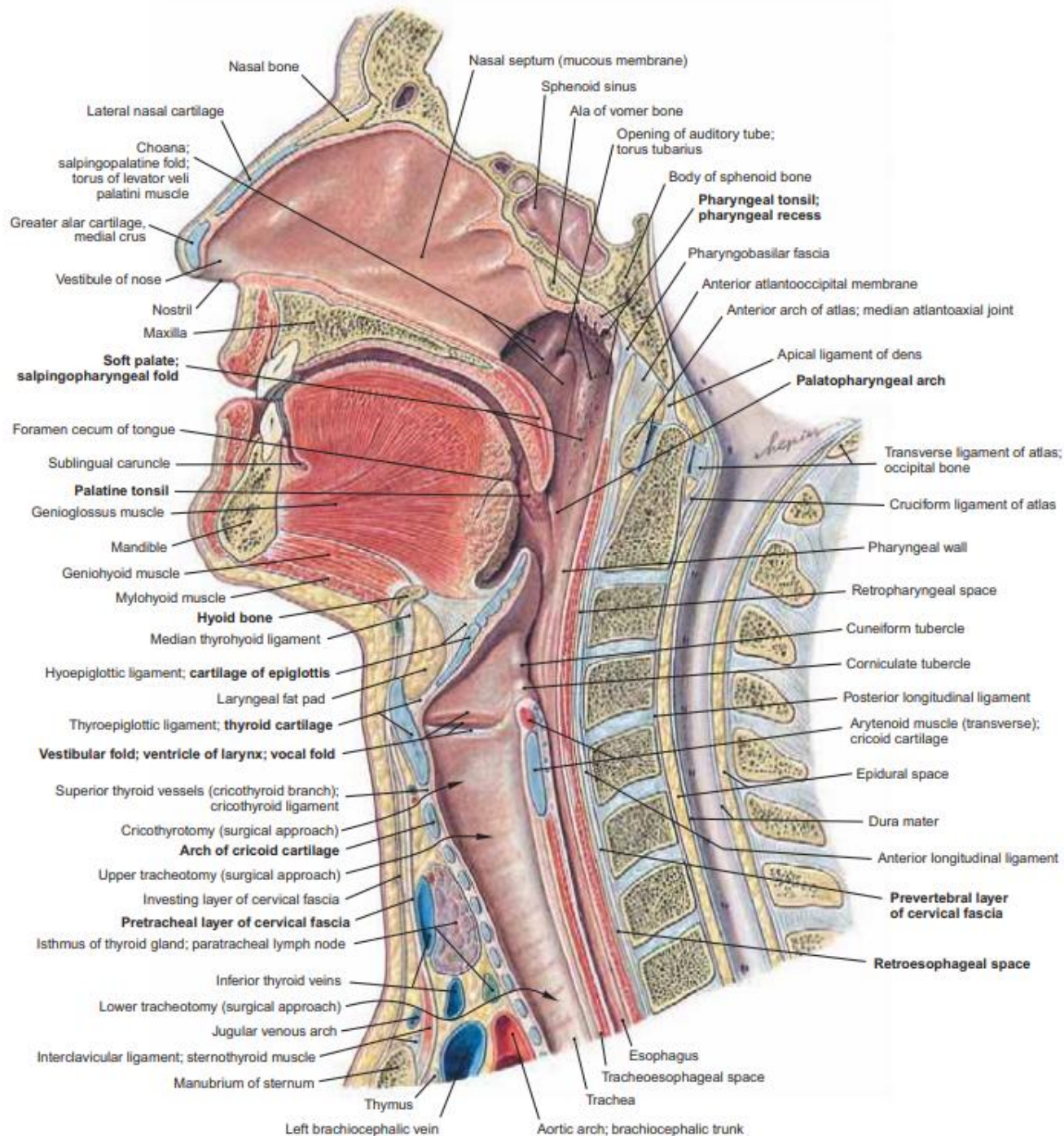

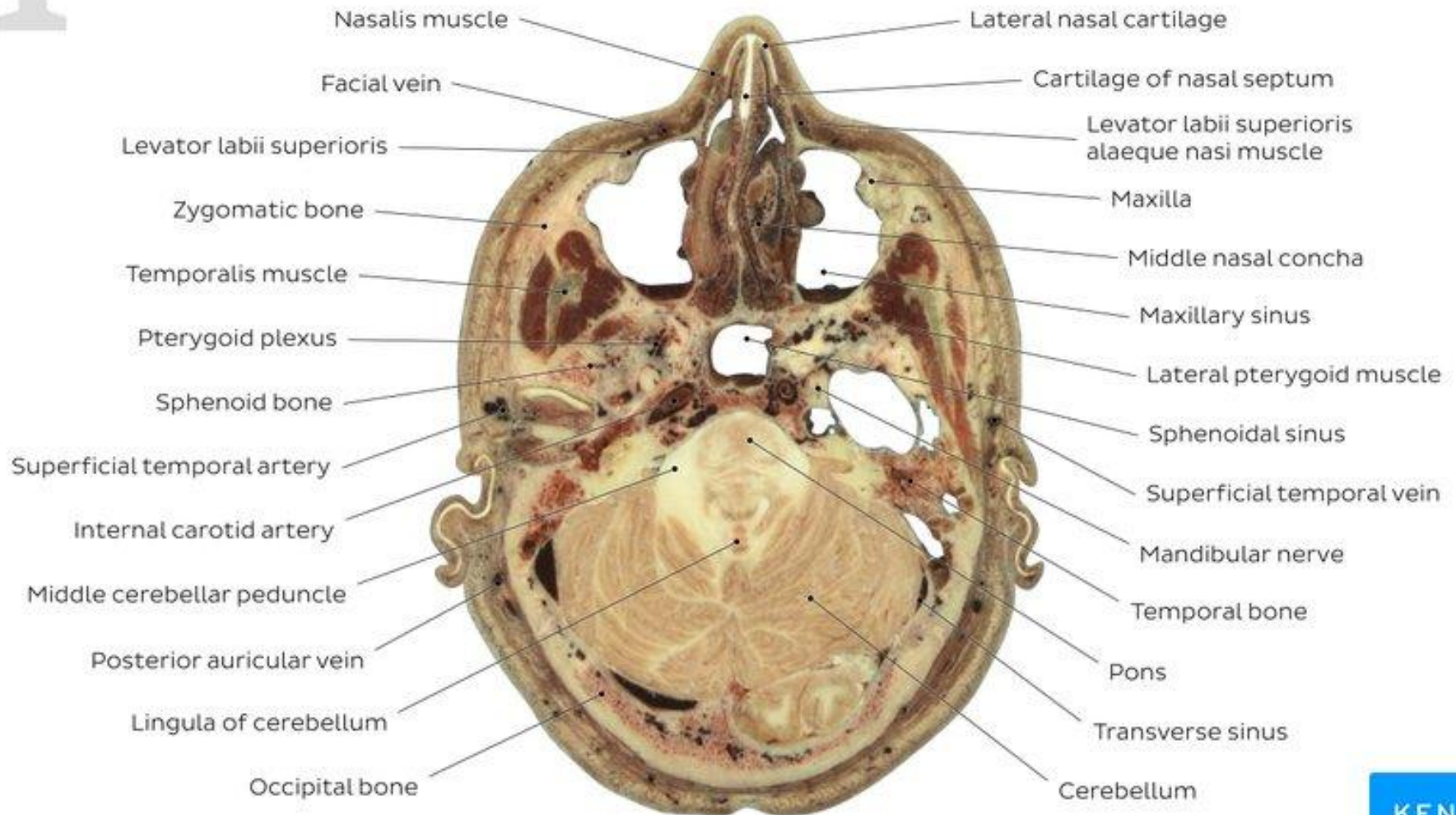

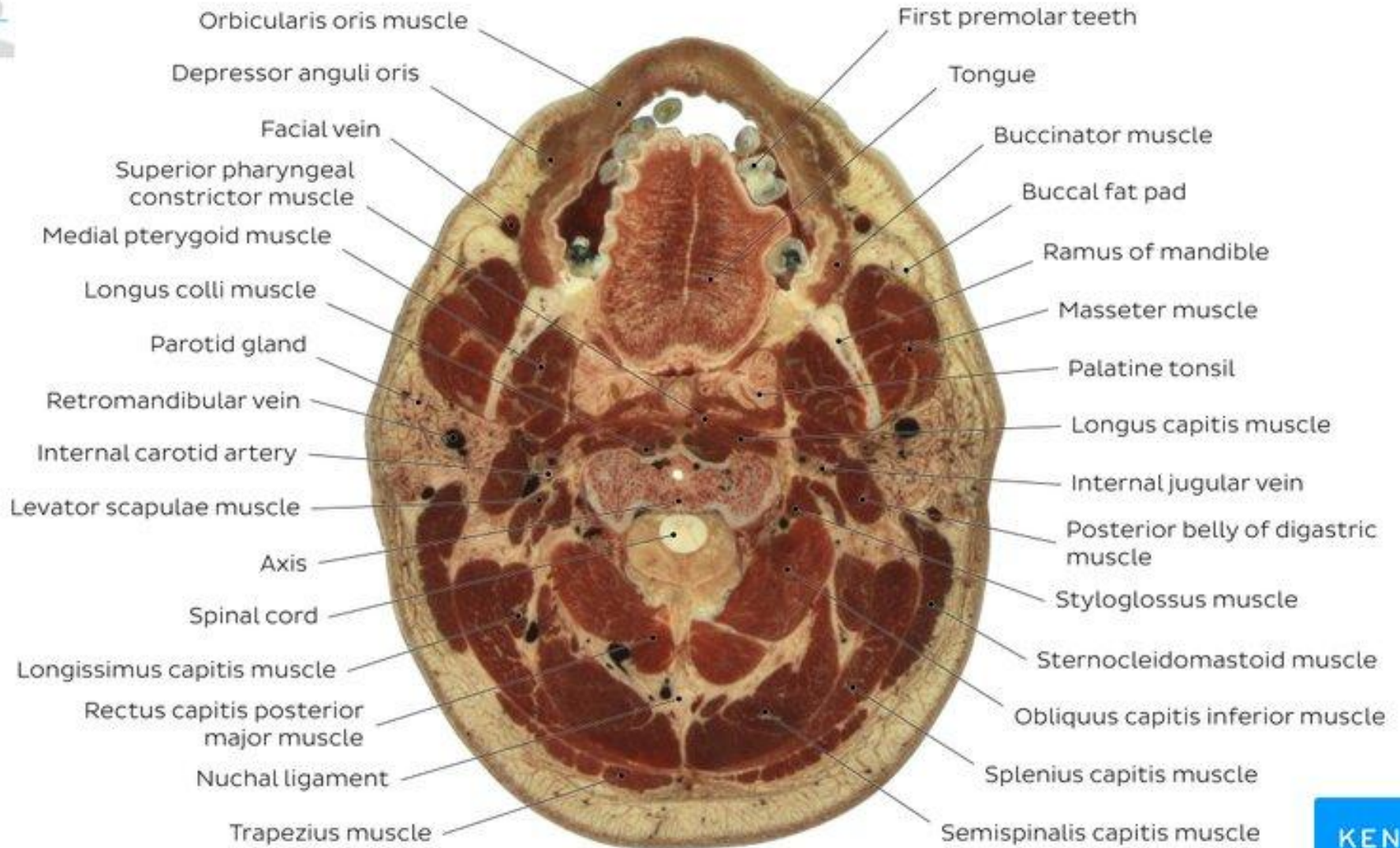

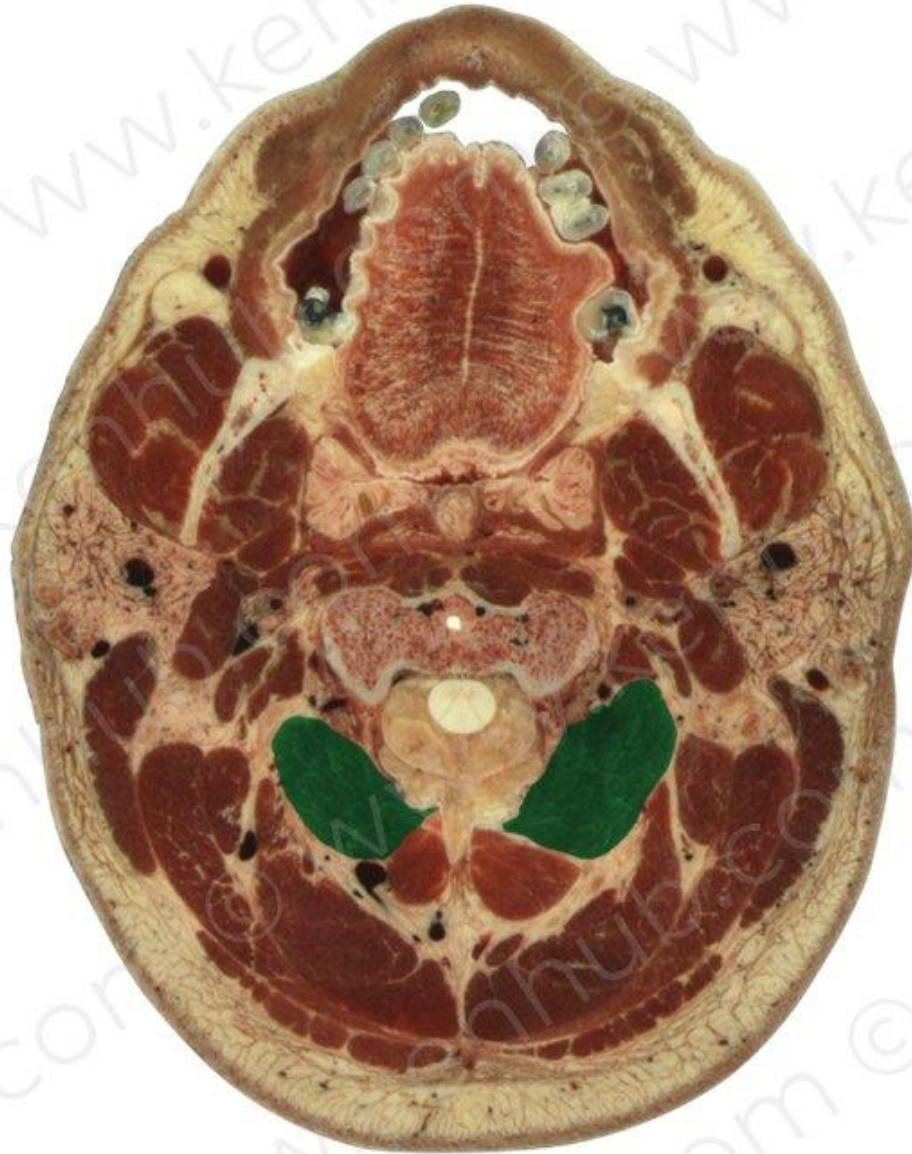

FIGURE 605.1 Superior View of the Extraocular Muscles of the Right Eye



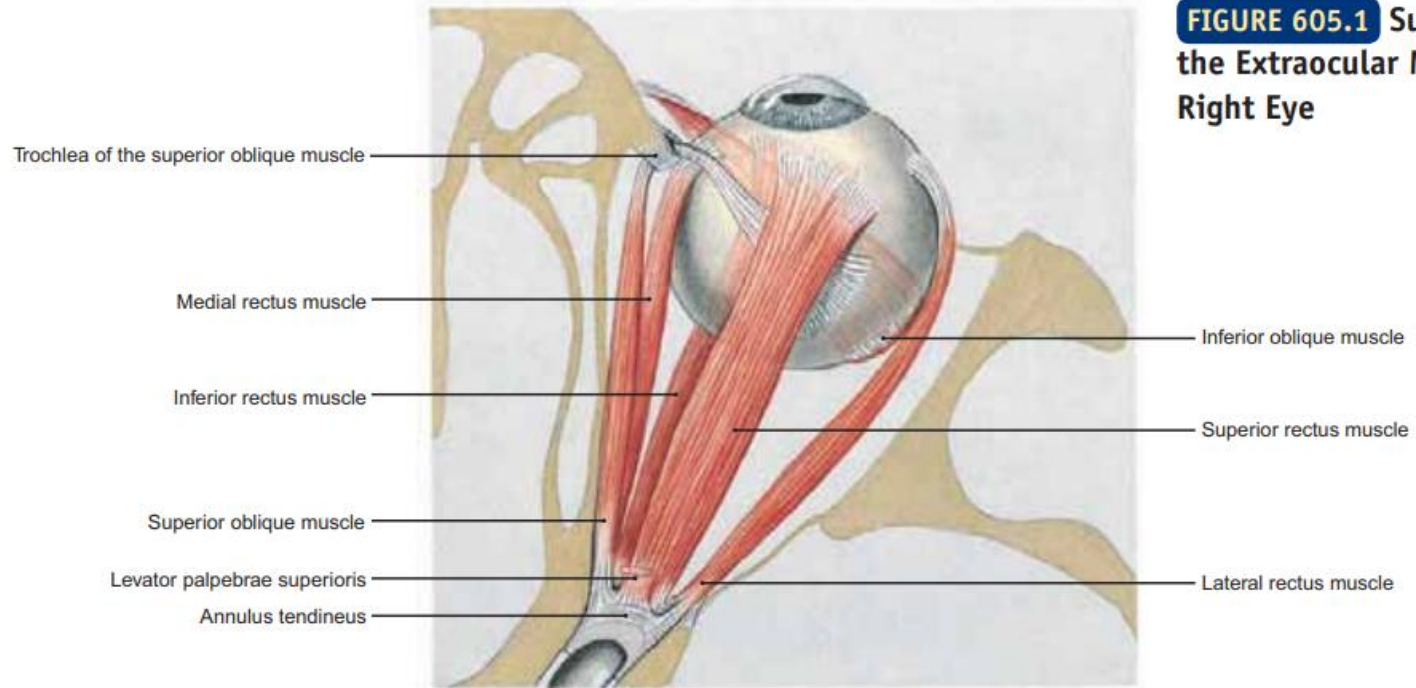

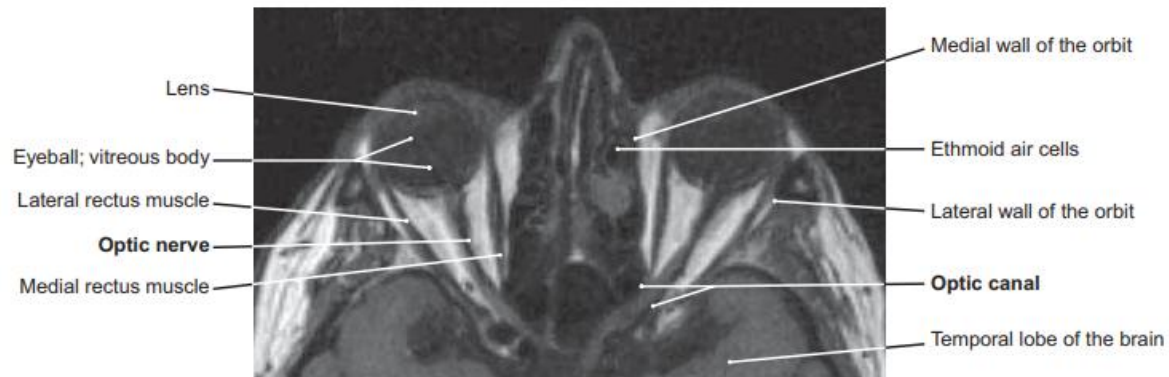

Anterior (Ventral) Division

Hypoglossal (accompanies CN XII)

- 1 Geniohyoideus [C1-C2]
- 2 Thyrohyoideus [C1-C2]

Descending Hypoglossal (Inf. root-Ansa Cervicalis)

- 3 Omohyoideus [C1-C3]

Ansa Cervicalis (Hypoglossi)

- 4 Sternohyoideus [C1-C3]
- 5 Sternothyroideus [C1-C3]

Sternocleidomastoideus [C2-C3]

Levator scapulae [C3-C4]

Longus capitis [C1-C4]

Longus colli [C2-C7]

* 10 Rectus capitis anterior [C1-C2]

Rectus capitis lateralis [C1-C2]

11 Scaleni anterior [C4-C6]

12 Scaleni medius [C3-C8]

13 Scaleni posterior [C6-C8]

14 Subclavius [C5-C6]

Trigeminal (CN V)

Mandibular (CN V₃)

Medial Pterygoid

1 Tensor veli palatini

Anterior trunk

Masseteric

2 Masseter

Deep Temporal

3 Temporalis

Lateral (External) Pterygoid

4 Lateral Pterygoid

5 Medial Pterygoid

Buccinator

6 Buccinator 3 mixed

Posterior trunk

Inferior Alveolar-mylohyoid branch

7 Mylohyoideus

8 Digastricus-anterior belly

Facial (CN VII)

1 Digastricus-posterior belly

2 Stylohyoideus

3 Muscles of facial expression

Glossopharyngeal (CN IX)

1 Stylopharyngeus

Key: The locations of the axial slices are indicated by vertebral level. Peripheral nerves of the neck and shoulder are named and colored. The muscles supplied by a nerve are colored to match the nerve and numbered. Muscles marked with * are not shown on the axial sections.



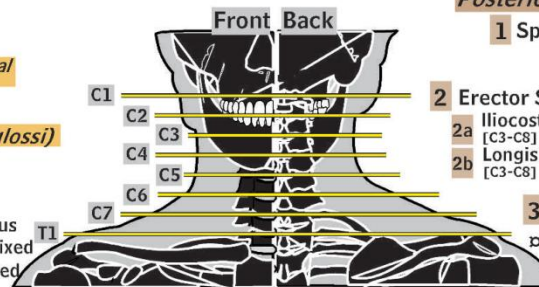

Posterior (Dorsal) Division

1 Splenius

2 Erector Spinae

2a Iliocostalis cervicis [C3-C8]

2b Longissimus cervicis [C3-C8]

3 Transversospinal

3a Semispinalis capitis (Complexus) [C1-C2]

3b Semispinalis cervicis (colli) [C1-T5]

3c Multifidus [C6-C8]

3d Rotatores breves [C2-C8-segmental]

3e Rotatores longi [C2-C8-segmental]

3f Obliquus capitis superior [C1]

3g Obliquus capitis inferior [C1-C2]

3h Rectus capitis posterior major [C1]

3i Rectus capitis posterior minor [C1]

* 4 Interspinal [C2-C8-segmental]

* 5 Intertransverse [C2-C8-segmental]

* 6 Levator costarum [T1-T2]

* Suboccipital

Axillary

* 1 Teres minor [C5, C6]

2 Deltoid [C5, C6]

Long Thoracic

1 Serratus anterior [C5 - C7]

Vagus (CN X)

Pharyngeal (via Pharyngeal Plexus)

1 Pharyngeal

1a Palatopharyngeus

1b Palatoglossus

1c Constrictors 4 7

2 Soft palate

Superior Laryngeal-external branch

3 Cricothyroideus

4 Constrictor pharyngis inferior 1c

Recurrent (Inferior) Laryngeal

5 Larynx

5a Medial thyroarytenoid (Vocalis)

5b Lateral thyroarytenoid

5c Superior thyroarytenoid

5d Transverse arytenoid

5e Oblique arytenoid

* 5f Posterior cricoarytenoid

6 Tracheal

7 Constrictor pharyngis inferior 1c

Spinal Accessory (CN XI)

Cranial (via Pharyngeal Plexus)

1 Musculus uvula

2 Levator veli palatini

Spinal

3 Sternocleidomastoideus [C2-C3]

4 Trapezius [C3-C4]

6 mixed

Hypoglossal (CN XII)

1 Styloglossus

2 Intrinsic of tongue

3 Genioglossus

4 Hyoglossus

Dorsal Scapular

1 Levator scapulae [C5]

2 Rhomboideus minor [C5]

3 Rhomboideus major [C5]

7 mixed

Suprascapular

1 Supraspinatus [C5, C6]

2 Infraspinatus [C5, C6]

